



mRNA COVID-19 Vaccination and Development of CMR-confirmed Myopericarditis

Tahir Kafil, Mariana M Lamacie, Sophie Chenier, Heather Taggart, Nina Ghosh, Alexander Dick, Gary Small, Peter Liu, Rob S Beanlands, Lisa Mielniczuk, David Birnie, Andrew M Crean

doi: <https://doi.org/10.1101/2021.09.13.21262182>

This article is a preprint and has not been peer-reviewed [what does this mean?]. It reports new medical research that has yet to be evaluated and so should not be used to guide clinical practice.

[Abstract](#)[Full Text](#)[Info/History](#)[Metrics](#)[Preview PDF](#)

ABSTRACT

Introduction Several case reports or small series have suggested a possible link between mRNA COVID vaccines and the subsequent development of myocarditis and pericarditis. This study is a prospective collection and review of all cases with a myocarditis/pericarditis diagnosis over a 2-month period at an academic medical center.

Methods Prospective case series from 1st June 2021 until 31st July 2021. Patients were identified by admission and discharge diagnoses which included myocarditis or pericarditis. Inclusion criteria: in receipt of mRNA vaccine within one month prior to presentation; The CMR protocol included cine imaging, native T1 and T2 mapping, late gadolinium enhancement and post contrast T1 mapping. All CMR studies were read in consensus by two experienced readers. Diagnosis was based on clinical presentation, ECG/echo findings and serial troponins and was confirmed in each case by CMR. Incidence was estimated from total doses of mRNA vaccine administered in the Ottawa region for the matching time-period. This data was obtained from the Public Health Agency of Ottawa.

Results 32 patients were identified over the period of interest. Eighteen patients were diagnosed with myocarditis; 12 with myopericarditis; and 2 with pericarditis alone. The median age was 33 years (18-65 years). The sex ratio was 2 females to 29 males. In 5 cases, symptoms developed after only a single dose of mRNA vaccine. In 27 patients, symptoms developed after their second dose of. Median time between vaccine dose and symptoms was 1.5 days (1-26 days). Chest pain was the commonest symptom, but many others were reported. Non-syncopal non-sustained ventricular tachycardia was seen in only a single case. Median LV ejection fraction (EF) was 57% (44-66%). Nine patients had an LVEF below the normal threshold of 55%. Incidence of myopericarditis overall was approximately 10 cases for every 10,000 inoculations.

Summary and Conclusions This is the largest series in the literature to clearly relate the temporal relationship between mRNA COVID vaccination, symptoms and CMR findings. In most patients, symptom onset began within the first few days after vaccination with corresponding abnormalities in biomarkers and on ECG. Cardiac MRI confirmed acute myocardial and pericardial changes with the presence of edema demonstrated with both tissue mapping and late gadolinium enhancement. Symptoms settled quickly with standard therapy and patients were discharged within a few days. No major adverse cardiac events and no significant arrhythmias were noted during inpatient stay. Further follow up will be required to ascertain the longer-term outcomes of this patient group.

Introduction

At the end of May 2021, the World Health Organization (WHO) vaccine safety committee issued a statement of interest regarding reported cases of myocardial and/or pericardial inflammation occurring in patients subsequent to vaccination with COVID-19 mRNA vaccines(1). This followed a small number of reported cases from Israel and the United States(2–4). Data analyses in the US confirmed that the observed number of cases exceeded the expected number of cases in the 16-24 year-old age group. Cases appeared to be mainly in males and to develop shortly after the 2nd dose had been administered(5).

Although the Public Health Agency of Canada did not, initially, report higher rates of myocarditis compared to background historical trends, clinicians in our health region were aware of the phenomenon. A local task force was convened by Ottawa region cardiologists based at the 4 main admitting hospitals - and a decision taken to centralize admissions and investigations for post-vaccine inflammation at the University of Ottawa Heart Institute. This paper is a prospective case series describing clinical and cardiac MRI (CMR) findings over the first 2 months of this process.

Methods

Case selection

This was a prospective case series of all patients presenting to a single academic center with a suspected diagnosis of post vaccine myocarditis or pericarditis. The electronic health record was used to identify all patients with a compatible admission diagnosis between 1st June until 31st July 2021. All patients underwent echo, CMR and daily ECGs and Troponin. Dates and types of mRNA vaccine were recorded for each subject. Modified Lake Louise criteria(6) were used to make a diagnosis of myocarditis. Typical clinical and imaging findings were used to formulate a diagnosis of pericarditis.

Image acquisition

Cardiac MRI (CMR) was performed on a 1.5T unit (Siemens Aera, Siemens Healthineers, Erlangen, Germany) according to standardized protocols(7). The protocol included a) short axis steady state free precession (SSFP) cine imaging in short axis (slice thickness 8mm, gap 2mm) from base to apex; b) inline motion corrected native T1 and T2 maps in the short axis at basal, mid and apical levels as well as in the 3 and 4 chamber positions; c) dynamic resting perfusion; d) post contrast axial T1-VIBE images; e) post contrast SSFP single slice 2, 3 and 4 chamber cine imaging; f) single shot and segmented inversion recovery gradient echo late gadolinium enhancement (LGE) images 10 min-15 min after single-dose (0.1 mmol/kg) of macrocyclic Gadobutrol (Gadavist, Bayer Healthcare LLC); and g) post contrast T1 maps to match the native T1 slices.

Image processing

All CMR studies were reviewed and processed offline (cvi42, Circle Cardiovascular Imaging, Calgary). Ventricular volumes, mass and function were measured in conventional fashion. T1 and T2 maps were analyzed visually, with the aid of pixel-probing to determine absolute values. Formal segmental analysis was not performed, because of the issue of volume averaging small amounts of abnormal myocardium with large amounts of normal myocardium, thus risking a false negative report. Studies were reviewed by two experienced certified cardiologists or radiologists and a consensus sought on one of 4 possible final diagnoses: a) no evidence of myocardial or pericardial inflammation; b) myocarditis present; c) pericarditis present; d) myopericarditis present.

Public Health Data (Ottawa Region)

We collated data on all vaccinations performed in the Ottawa area relevant to the study period, provided by Public Health Ottawa. Data are publicly available for download at: <https://open.ottawa.ca>. We recorded all vaccinations given in the Ottawa area between 1st June and 31st July 2021. These data were used to provide a denominator to calculate incidence of myopericarditis.

Institutional Review Board (IRB)

This was an IRB-approved HIPPA/PHIPPA compliant study. The need for informed consent was waived by the IRB.

Results

Thirty-two patients were assessed over the study period (**Table 1**). and The median age was 33 years, 29 males, 3 females. Twenty-seven patients developed symptoms after their second vaccine dose, while 5 patients had received only a single dose at the time of presentation. Every patient had received at least one dose of an mRNA vaccine. The most common combination was Pfizer/Moderna followed by Moderna/Moderna. Only 2 patients received Astra Zeneca vaccine (both as the initial dose followed by a Moderna 2nd dose).

[Collapse inline](#)

Sample size	32
Age	33 (18 - 65)
Male	29 (90.6%)
Single dose vaccine only:	5
Pfizer	2
Moderna	3
Double dose vaccine:	27
Pfizer/Moderna	12
Pfizer/Pfizer	5
Astra Zeneca/Moderna	2
Moderna/Moderna	8
Days from last vaccination to symptom onset	1.5 (1 - 26)
Length of hospital stay (days)**	4 (1 - 8)
Peak troponin	494 (3 - 18,159)
Peak NT-proBNP	1052 (50 - 12544)
Peak CRP	38 (0.6 - 180)
Peak ESR	15 (2 - 87)
ECG at presentation	
Normal	10
ST elevation	9
ST elevation with T wave inversion	3
T wave inversion only	3
Sinus tachycardia	2
SVT	1
Atrial flutter	1
Ventricular bigeminy	1
1 st degree heart block	2
all observations are median (range), unless otherwise stated	
** 2 patients were not admitted	

[Collapse inline](#)

Days from last vaccination to CMR study	12 (3 - 62)
LVEF	57 (44 - 66)
>54%	23
<55%	9
Native T2 signal present in myocardium	
Yes	27
No	5*
LGE present	
Myocardium alone	18
Myocardium and pericardium	12
Pericardium alone	2*
all observations are median (range), unless otherwise stated	
* 2 of these cases were isolated pericarditis.	

[Collapse inline](#)

Author	Cohort size	Males	Median Age	Vaccine to Sa onset	LVEF<55% at presentation	CMR done	Myocarditis only	Myo pericarditis	Pericarditis only
Montgomery(20)	23	23	25	4 days	4/23	8/23	23 ¹	0	0
Bautista Garcia(22)	1	1	39	6 hours	0/1	1/1	1	0	0
Albert(23)	1	1	24	4 days	0/1	1/1	1	0	0
Kim(24)	4	3	24	2.5 days	2/4	4/4	4	0	0
Rosner(25)	7	7	24	3-7 days	4/7	7/7	7	0	0
Diaz(14)	57 ²	42	36 ³	3.5 days	Not given ⁴	0/57	20	0	37
Abu Mouch(2)	6	6	22	1-3 days	2/6	6/6	5	1	0
Habib(26)	1	1	37	3 days	0/1	1/1	1	0	0
Watkins(27)	1	1	20	2 days	0/1	1/1	1	0	0
Shaw(16)	4	2	24	3-25 days	1/4	4/4	4	0	0
Singh(28)	1	1	24	3 days	0/1	1/1	1	0	0
Vidula(29)	5 ⁵	2	21	4-21 days	2/5	3/5	2	0	2
Stankova(18)	5	4	21	3 days	1/5	5/5	0	5/5	0
Minocha(30)	1	1	17	1 day	1/1	1/1	1	0	0
Snajiri(3)	7	7	17	1-3 days	0/7	0/7	unclear	unclear	unclear
Mansour(31)	2	1	23	1-2 days	1/2	2/2	2	0	0
Muthukumar(10)	1	1	52	1 day	1/1	1/1	1	0	0
Ammirati(12)	1	1	56	1 day	0/1	1/1	1	0	0
Marshall(4)	7	7	17	2-3 days	1/7	7/7	5	2	0
OTTAWA COHORT	32	29	33	1.5 days	9/32	32/32	18	12	2

¹Diagnosis based on Brighton Collaboration (15 cases) plus Lake Louise CMR criteria (8 cases)

²Administrative data only, no imaging findings reported

³Median age in myocarditis patients; pericarditis patients were older with a median age of 59 years

⁴No imaging reported in the manuscript although note that 40% of patients received treatment for heart failure symptoms despite having had no prior episodes of heart failure

⁵Only 4 cases are listed in the table. The fifth case was an episode of stress cardiomyopathy in a 60-year-old female. One of the 2 cases of reduced LVEF was in this patient

Clinical presentation

Time from last vaccination to presentation with symptoms was a median of 1.5 days (Table 1). A variety of symptoms were reported, with the commonest being chest pain, breathlessness, fever and chills (Figure 1). All patients were hemodynamically stable; no patient had an audible friction rub.



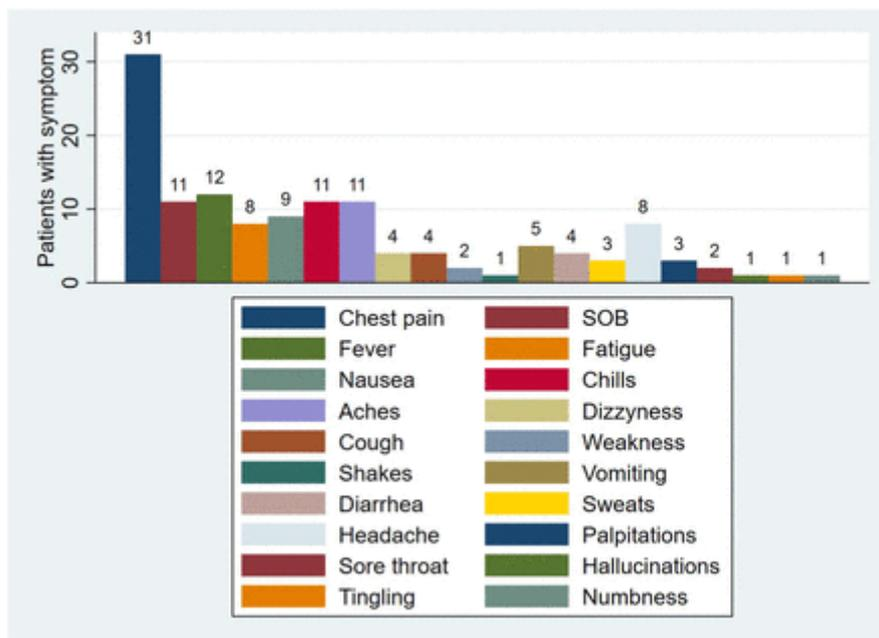

[Download figure](#)

[Open in new tab](#)

Figure 1.

Frequency of symptoms following vaccination with COVID-19 mRNA vaccine

Initial investigations

Twenty-two patients had an abnormal ECG at presentation with the commonest abnormalities being diffuse ST segment elevation (STE) with PR depression (9 patients) and STE with T wave inversion (3 patients). Ten patients had a normal ECG at presentation. Biomarkers such as troponin, NTpro-BNP, CRP and ESR were uniformly mildly elevated at the time of presentation, although declined quickly during admission. No cases of COVID-19 were identified by PCR.

Cohort as a proportion of all COVID-19 doses of mRNA vaccine administered locally over the same timeframe

There were 15,997 doses of Moderna vaccine, and 16,382 doses of Pfizer vaccine administered over the study period, for a total of 32,379 doses. Note that these numbers represent a mixture of first and second doses. Therefore, if our cohort captured all cases in the Ottawa area, then the incidence of myocarditis would be 0.1% of all vaccine doses (32 cases/32,379 doses x 100), or 10 cases of myocarditis for every 10,000 doses of vaccine. The numbers by vaccine type are: 7 cases of myocarditis after a most recent dose of Pfizer vaccine compared to 16,382 doses administered, for an incidence of 0.04% or 4 cases per 10,000 inoculations. 25 cases of myocarditis occurred after a most recent dose of Moderna vaccine, compared to 15,997 doses administered, for an incidence of 0.16% or 16 cases of myocarditis per 10,000 inoculations. In the same time-period, 587 dose of Astra Zeneca vaccine were administered. We did not encounter any cases of myopericarditis where this vaccine was the proximate inoculate prior to symptomatic presentation.

In-hospital course

Thirty out of 32 patients were admitted to the hospital for observation with continuous telemetry and analgesia; 2 patients were followed closely as outpatients. Patients were discharged after resolution of symptoms and clear trend for Troponin improvement. Median hospital stay was 4 days. Since a distinction between pure myocarditis versus myopericarditis was not initially possible, most patients were empirically treated initially with high dose aspirin and colchicine, and symptoms resolved quickly in all cases. No patient required steroid or other immunosuppressive therapy. Two patients were in a stable atrial arrhythmia at presentation – one with pre-existing paroxysmal atrial flutter and the other with non-sustained atrial tachycardia which converted spontaneously. One patient experienced a single 11-beat run of asymptomatic self-terminating ventricular tachycardia during admission, but there were no other significant rhythm disturbances.

Imaging findings

No myocardial abnormalities were detected by in-patient echocardiography. Three patients had detectable pericardial effusion (1 trivial, 1 small, 1 moderate). On CMR isolated myocarditis was the commonest abnormality (18 patients), followed by myopericarditis (10 patients). The 2 patients with isolated pericarditis had normal myocardial appearances. All areas of the LV myocardium were affected, although the basal inferolateral wall was particularly commonly involved (**Figures 2-4**). One patient with isolated pericarditis had suggestion of early constriction with septal flattening, during deep inspiration, on real time cine imaging

(Figure 5). No patient developed heart failure symptoms although just under one third of the cohort had mild LV dysfunction with an LVEF < 55% at CMR. Significant LV dysfunction was not seen however, with the lowest EF value being 44%.



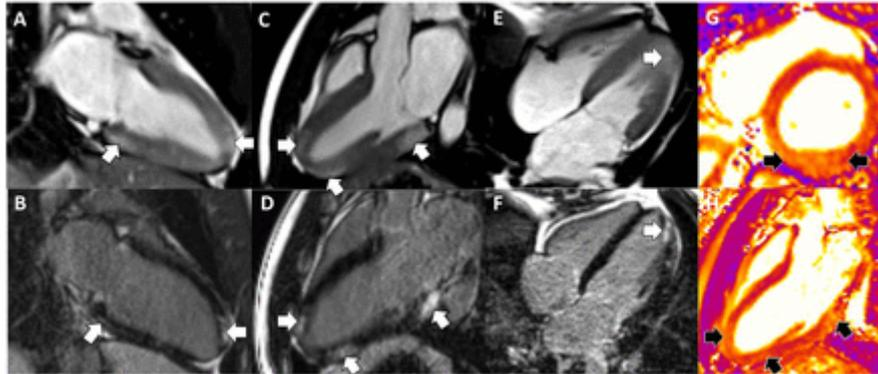

[Download figure](#)

[Open in new tab](#)

Figure 2.

Man in his 20s with symptoms of fever, chills, fatigue, shortness of breath and chest pain which developed one day following the second dose of a Pfizer (dose 1)/Moderna (dose 2) mRNA vaccine regimen.

Matching pairs of post-contrast SSFP cine images (A,C,E) with accompanying LGE images (B, D, F) demonstrate multifocal areas of enhancement (white arrows), at several sites within the left ventricle. Native T2 maps (G, H) confirm the presence of edema (black arrows) at corresponding sites, indicative of an acute inflammatory response, with T2 values in excess of 70 milliseconds.



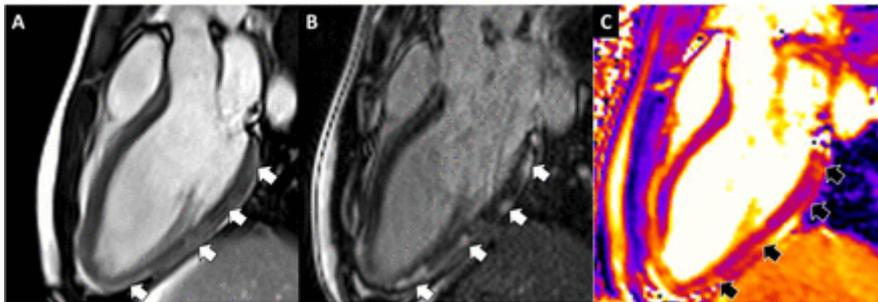

[Download figure](#)

[Open in new tab](#)

Figure 3.

Man in his late teens with symptoms of fever, malaise, cough, shortness of breath and chest pain which developed less than 12 hours after receiving the second dose of a Pfizer (dose 1)/Moderna (dose 2) mRNA vaccine regimen.

SSFP post contrast cine images (A), LGE images (B) and native T2 map (C) all show multifocal areas of edema (black arrows) and enhancement (white arrows) along the full length of the inferolateral wall.



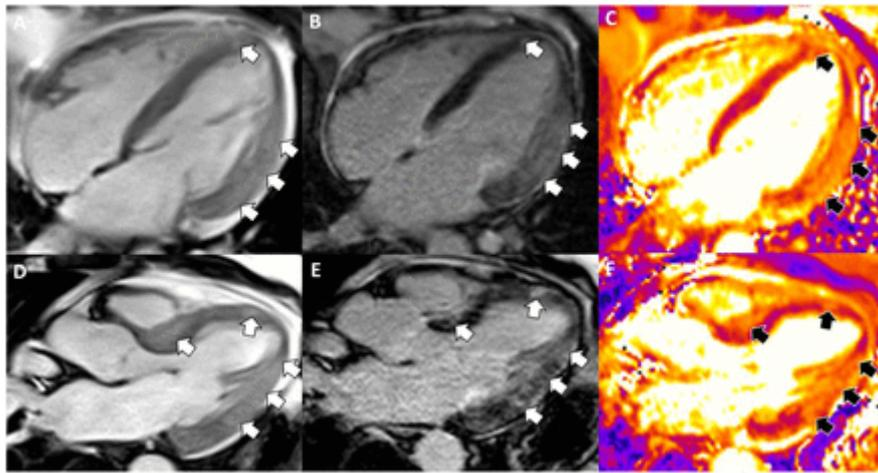

[Download figure](#)

[Open in new tab](#)

Figure 4.

Man in his 50s with symptoms of fever, night-sweats, diarrhea, headache, chills, nausea, vomiting and chest pain which developed within 24 hours of receiving the second dose of a Moderna (dose 1)/Moderna (dose 2) mRNA vaccine regimen.

SSFP (A, D), LGE (B, E) and native T2 maps (C, F) images demonstrate extensive edema (black arrows) and enhancement (white arrows) through the left ventricular myocardium. At presentation, the patient had a mildly reduced ejection fraction of 45%.



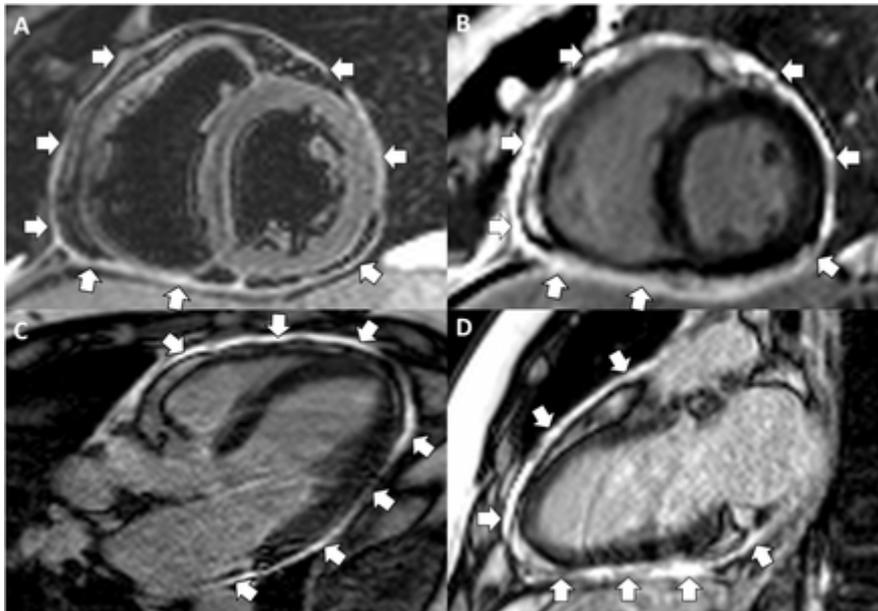

[Download figure](#)

[Open in new tab](#)

Fig 5.

Man in his 50s with symptoms of diarrhea, headache and chest pain which developed 6 days after receiving second dose of a Pfizer (dose 1)/Pfizer (dose 2) mRNA vaccine regimen.

T2 weighted adiabatic inversion recovery images (A) reveal circumferential pericardial thickening with increased water signal (arrows). Late gadolinium enhancement images (B-D) demonstrate intense contrast enhancement (arrows). This patient also had evidence of mild septal flattening with inspiration, suggestive of early constrictive physiology.

Outcomes

Median in-patient length of stay was 4 days, with all patients asymptomatic at the time of discharge. There have been no re-admissions to date. Subsequent outpatient follow-up has not identified concerns, although repeat CMR - to ensure full resolution of tissue abnormalities - is outstanding in all our subjects.

Discussion

We report on 32 cases of consecutively presenting CMR-confirmed case myocarditis/pericarditis to an academic medical center following vaccination with one of two available COVID-19 mRNA vaccines. We believe that this is the largest series of patients with myocarditis (alone or myopericarditis) to date and the largest to report CMR findings, as well as the first report from Canada. The strengths of our series include central admission to the only cardiology center for a wide catchment area in a socialized health care system. As well as a clearly defined investigation protocol which included CMR imaging with tissue mapping in all cases. Our cases demonstrate a tight temporal association between receipt of mRNA vaccine and subsequent development of symptoms in a relatively short time frame afterwards. CMR was able to identify tissue level involvement in every case. Short term outcomes were good, with no clinically significant arrhythmias in our cohort, despite mildly depressed LV function in one third of cases. There were no readmissions or deaths.

Myopericarditis is a recognized complication associated with numerous vaccines, in the United States accounting for 0.1% of all adverse reactions collected by the vaccine adverse effect reporting system (VAERS)(8). These reports, collected between 1990-2018, reveal that 79% of cases were in males and occurred mostly within 2 weeks of vaccination. An initial report from Israel in April 2021 highlighted an apparent sequential relationship between receipt of COVID-19 mRNA vaccine and myocarditis, most occurring in otherwise previously healthy young men and occurring with an incidence 5-25 times the usual background rate(9). The precise mechanism remains obscure and theories include a direct trophic effect of virus (though there are no reports of viral isolates from endomyocardial biopsy), and an exaggerated host immune response invoking both cytotoxic T cells in tandem with cytokine storm(10), despite engineered nucleoside modification designed to minimize this(11). As a result, both the Food and Drug Administration in the US, and the Public Health Agency of Canada have moved to add warning labels to Pfizer and Moderna mRNA vaccines highlighting the risk of inflammatory heart disease(12,13).

The true incidence of inflammatory heart disease following mRNA vaccine remains uncertain. A recent report from 40 hospitals in the same medical system and with a common electronic health record collated all cases of myopericarditis and compared to the underlying vaccination rate in the region(14). They estimated an incidence of 1 case of myocarditis in 100,000 vaccinations – and, separately, 1.8 cases of pericarditis per 100,000 vaccinations. That our data should suggest a tenfold higher incidence seems surprising. However, it is important to understand that the report of Diaz et al was essentially based upon the collection of administrative health data and not upon the direct investigation of patients with a

protocolized approach, as we used in our study. For example, their case definition of myocarditis is not reported and whether a reference standard such as CMR was used to confirm a clinical suspicion is not discussed. Lack of direct myocardial assessment risks under-recognition of cases. The authors themselves raise this as a limitation of their study. Data from the Center for Disease Control (CDC) also report a lower incidence than that in our study. Using myocarditis cases reported to VAERS with onset within 7 days after dose 2 of an mRNA vaccine, crude reporting rates (i.e., using confirmed and unconfirmed cases) per million second dose recipients were calculated using national COVID-19 vaccine administration data as of June 11, 2021. The highest reporting rates were among males aged 12-17 years and those aged 18-24 years (62.8 and 50.5 reported myocarditis cases per million second doses of mRNA COVID-19 vaccine administered, respectively). We were not able to break down the denominator of all vaccinations in the Ottawa area by age. Therefore, although our patients were largely in the vulnerable 18-30 age category, our denominator included the full adult age spectrum. As such it is possible that the numbers, we quote are an underestimate of incidence for the 18-30 age group itself. In support of this, is the initial report from Israel of a 1 in 3000 to 1 in 6000 incidence of myocarditis following vaccination in young adults(9).

Most reports have emphasized mild illness and brief in-hospital stay – and this was our experience also. However, one of the larger cohorts to date described the need for heart failure treatment in 40% of its myocarditis patients (despite an absence of prior heart failure episodes) and intensive care in 10%(14). That report also demonstrated a clear uptrend in admission for both myocarditis and pericarditis, compared with data for the two prior years. A limitation of that work was the lack of any reported imaging (echo or CMR) and therefore some uncertainty regarding the accuracy of the final diagnosis. Although we did not encounter clinical heart failure, our series identifies a higher proportion of patients with abnormal LVEF than most other studies. This is most likely because decrements in function were generally mild and difficult to recognize by echo, but apparent when CMR was used in every case as it was here.

It is unclear whether prior COVID-19 infection (which may also cause myocarditis(15)), ‘primes’ the immune system for a more aggressive response following vaccination. Most reported cases had no prior COVID infection (true also in our series), although the report by Shaw et al of 4 patients included 2 with a definite prior COVID-19 diagnosis(16). Arrhythmia appears rare, even though ventricular arrhythmias were observed frequently in patients with COVID-19 and cardiac injury(17). Despite this only one case of paroxysmal VT was reported in the BNT162b2 (BioNTech Pfizer) vaccine trial(18), and only a single paroxysmal episode was seen in 1 patient in our cohort, who remained asymptomatic.

Where CMR was done in prior reports, the overwhelming diagnosis was that of myocarditis. Our cohort included many more cases which we interpreted as myopericarditis and this was generally in patients in whom there was clear edema and enhancement of pericardium overlying a myocarditic segment – in other words pericardial inflammation was an epiphenomenon of myocardial inflammation; this was also demonstrated in the case series from Starekova et al(19). True isolated diffuse pericarditis was rare in the literature and in our own cohort.

Study limitations

We acknowledge that association does not, by itself, provide evidence of causation - although the tight temporal coupling between vaccination and symptom onset represents a strong causal signal, also described in other reports. We do not yet have more than immediate short term outcome data. We quote calculated incidences of myocarditis per 10,000 inoculations but recognize that the public health data is imperfect and did not allow for distinction between first and second doses. We acknowledge that - despite central referral - our capture of cases may have been incomplete. Finally, we did not routinely test for other causes of myocarditis, as prior data suggested this would have been low yield(20).

Conclusion

Myocarditis appears to be an unpredictable and relatively infrequent side effect following vaccination with COVID-19 mRNA vaccines, is most common in younger males and appears to be self-limiting with supportive therapy. This is relevant to the ongoing public debate regarding proposals for vaccination of children under the age of 16, in whom the balance of benefit and risk may be more finely balanced(21). Our findings may also contribute to the debate regarding booster vaccine doses in those with prior documented myocarditis episodes. Ongoing monitoring using large scale national reporting systems is essential for both the prevalence and relevance of post-vaccine myocarditis to be truly understood.

Bibliography

1. COVID-19 subcommittee of the WHO Global Advisory Committee on Vaccine Safety (GACVS): updated guidance regarding myocarditis and pericarditis reported with COVID-19 mRNA vaccines [Internet]. [cited 2021 Aug 6]. Available from: <https://www.who.int/news/item/09-07-2021-gacvs-guidance-myocarditis-pericarditis-covid-19-mrna-vaccines> **Google Scholar**
2. Abu Mouch S, Roguin A, Hellou E, Ishai A, Shoshan U, Mahamid L, et al. Myocarditis following COVID-19 mRNA vaccination. *Vaccine*. 2021 Jun 29;39(29):3790–3793. **Google Scholar**
3. Snapiri O, Rosenberg Danziger C, Shirman N, Weissbach A, Lowenthal A, Ayalon I, et al. Transient Cardiac Injury in Adolescents Receiving the BNT162b2 mRNA COVID-19 Vaccine. *Pediatr Infect Dis J*. 2021 Jun 2; **Google Scholar**
4. Marshall M, Ferguson ID, Lewis P, Jaggi P, Gagliardo C, Collins JS, et al. Symptomatic Acute Myocarditis in Seven Adolescents Following Pfizer-BioNTech COVID-19 Vaccination. *Pediatrics*. 2021 Jun 4; **Google Scholar**
5. Jenco M. CDC confirms 226 cases of myocarditis after COVID-19 vaccination in people 30 and under. *AAP News*. 2021 Aug 5; **Google Scholar**
6. Ferreira VM, Schulz-Menger J, Holmvang G, Kramer CM, Carbone I, Sechtem U, et al. Cardiovascular magnetic resonance in nonischemic myocardial inflammation: expert recommendations. *J Am Coll Cardiol*. 2018 Dec 18;72(24):3158–3176. **FREE Full Text Google Scholar**
7. Kramer CM, Barkhausen J, Bucciarelli-Ducci C, Flamm SD, Kim RJ, Nagel E. Standardized cardiovascular magnetic resonance imaging (CMR) protocols: 2020 update. *J Cardiovasc Magn Reson*. 2020 Feb 24;22(1):17. **PubMed Google Scholar**

8. Su JR, McNeil MM, Welsh KJ, Marquez PL, Ng C, Yan M, et al. Myopericarditis after vaccination, Vaccine Adverse Event Reporting System (VAERS), 1990-2018. *Vaccine*. 2021 Jan 29;39(5):839–845. [Google Scholar](#)
9. Vogel G. Israel reports link between rare cases of heart inflammation and COVID-19 vaccination in young men. *Science*. 2021 Jun 1; [Google Scholar](#)
10. Muthukumar A, Narasimhan M, Li Q-Z, Mahimainathan L, Hitto I, Fuda F, et al. In Depth Evaluation of a Case of Presumed Myocarditis Following the Second Dose of COVID-19 mRNA Vaccine. *Circulation*. 2021 Jun 16; [Google Scholar](#)
11. Karikó K, Buckstein M, Ni H, Weissman D. Suppression of RNA recognition by Toll-like receptors: the impact of nucleoside modification and the evolutionary origin of RNA. *Immunity*. 2005 Aug;23(2):165–175. [CrossRef](#) [PubMed](#) [Web of Science](#) [Google Scholar](#)
12. FDA To Add Myocarditis, Pericarditis Warning To mRNA COVID-19 Vaccines - ProQuest [Internet]. [cited 2021 Aug 6]. Available from: <https://www-proquest-com.myaccess.library.utoronto.ca/docview/2546583276?accountid=14771&pq-origsite=primo> [Google Scholar](#)
13. Reports of myocarditis and pericarditis after COVID-19 vaccination: Communiqué to health practitioners (June 3, 2021) - Canada.ca [Internet]. [cited 2021 Aug 6]. Available from: <https://www.canada.ca/en/public-health/services/diseases/2019-novel-coronavirus-infection/guidance-documents/reports-myocarditis-pericarditis-after-vaccination-communique-health-practitioners-june-3-2021.html> [Google Scholar](#)
14. Diaz GA, Parsons GT, Gering SK, Meier AR, Hutchinson IV, Robicsek A. Myocarditis and Pericarditis After Vaccination for COVID-19. *JAMA*. 2021 Aug 4; [Google Scholar](#)
15. Ng M-Y, Ferreira VM, Leung ST, Yin Lee JC, Ho-Tung Fong A, To Liu RW, et al. Patients Recovered From COVID-19 Show Ongoing Subclinical Myocarditis as Revealed by Cardiac Magnetic Resonance Imaging. *JACC Cardiovasc Imaging*. 2020 Nov;13(11):2476–2478. [Google Scholar](#)
16. Shaw KE, Cavalcante JL, Han BK, Gössl M. Possible Association Between COVID-19 Vaccine and Myocarditis: Clinical and CMR Findings. *JACC Cardiovasc Imaging*. 2021 Jun 16; [Google Scholar](#)
17. Li C, Jiang J, Wang F, Zhou N, Veronese G, Moslehi JJ, et al. Longitudinal correlation of biomarkers of cardiac injury, inflammation, and coagulation to outcome in hospitalized COVID-19 patients. *J Mol Cell Cardiol*. 2020 Oct;147:74–87. [Google Scholar](#)
18. Polack FP, Thomas SJ, Kitchin N, Absalon J, Gurtman A, Lockhart S, et al. Safety and Efficacy of the BNT162b2 mRNA Covid-19 Vaccine. *N Engl J Med*. 2020 Dec 31;383(27):2603–2615. [CrossRef](#) [PubMed](#) [Google Scholar](#)
19. Starekova J, Bluemke DA, Bradham WS, Grist TM, Schiebler ML, Reeder SB. Myocarditis Associated with mRNA COVID-19 Vaccination. *Radiology*. 2021 Jul 20;211430. [Google Scholar](#)
20. Montgomery J, Ryan M, Engler R, Hoffman D, McClenathan B, Collins L, et al. Myocarditis Following Immunization With mRNA COVID-19 Vaccines in Members of the US Military. *JAMA Cardiol*. 2021 Jun 29; [Google Scholar](#)
21. COVID-19 mRNA vaccines in adolescents and young adults: Benefit-risk discussion [Internet]. [cited 2021 Aug 5]. Available from: <https://www.cdc.gov/vaccines/acip/meetings/slides-2021-06.html> [Google Scholar](#)
22. Bautista García J, Peña Ortega P, Bonilla Fernández JA, Cárdenas León A, Ramírez Burgos L, Caballero Dorta E. Acute myocarditis after administration of the BNT162b2 vaccine against COVID-19. *Rev Esp Cardiol (Engl Ed)*. 2021 Apr 27; [Google Scholar](#)
23. Albert E, Aurigemma G, Saucedo J, Gerson DS. Myocarditis following COVID-19 vaccination. *Radiol Case Rep*. 2021 Aug;16(8):2142–2145. [Google Scholar](#)

24. Kim HW, Jenista ER, Wendell DC, Azevedo CF, Campbell MJ, Darty SN, et al. Patients With Acute Myocarditis Following mRNA COVID-19 Vaccination. *JAMA Cardiol.* 2021 Jun 29; [Google Scholar](#)
25. Rosner CM, Genovese L, Tehrani BN, Atkins M, Bakhshi H, Chaudhri S, et al. Myocarditis Temporally Associated with COVID-19 Vaccination. *Circulation.* 2021 Jun 16; [Google Scholar](#)
26. Habib MB, Hamamyh T, Elyas A, Altermanini M, Elhassan M. Acute myocarditis following administration of BNT162b2 vaccine. *IDCases.* 2021 Jun 16; **25**:e01197. [Google Scholar](#)
27. Watkins K, Griffin G, Septaric K, Simon EL. Myocarditis after BNT162b2 vaccination in a healthy male. *Am J Emerg Med.* 2021 Jun 29; [Google Scholar](#)
28. Singh B, Kaur P, Cedeno L, Brahim T, Patel P, Virk H, et al. COVID-19 mRNA Vaccine and Myocarditis. *EJCRIM.* 2021 Jun 14; **8**(7):002681. [Google Scholar](#)
29. Vidula MK, Ambrose M, Glassberg H, Chokshi N, Chen T, Ferrari VA, et al. Myocarditis and Other Cardiovascular Complications of the mRNA-Based COVID-19 Vaccines. *Cureus.* 2021 Jun 10; **13**(6):e15576. [Google Scholar](#)
30. Minocha PK, Better D, Singh RK, Hoque T. Recurrence of Acute Myocarditis Temporally Associated with Receipt of the mRNA Coronavirus Disease 2019 (COVID-19) Vaccine in a Male Adolescent. *J Pediatr.* 2021 Jun 22; [Google Scholar](#)
31. Mansour J, Short RG, Bhalla S, Woodard PK, Verma A, Robinson X, et al. Acute myocarditis after a second dose of the mRNA COVID-19 vaccine: a report of two cases. *Clin Imaging.* 2021 Jun 18; **78**:247–249. [Google Scholar](#)
32. Ammirati E, Cavalotti C, Milazzo A, Pedrotti P, Soriano F, Schroeder JW, et al. Temporal relation between second dose BNT162b2 mRNA Covid-19 vaccine and cardiac involvement in a patient with previous SARS-COV-2 infection. *Int J Cardiol Heart Vasc.* 2021 Jun; **34**:100774. [Google Scholar](#)